subclavian A

Date/ Page/

Rt subclavian
Rt common carotid
lt common carotid
lt subclavian
innominate A.

Med. = 1st part

ant intercostal artries (upper) 6
7-9
musclo phrenic a.
internal mamary a
sup epig
inf epig
rectus sheath
ext iliac
Thyro cervical Trunk
inferior thyroid a.
supra scapular
Tr cervical a.
lt vertebral a.
Rt vertebral + عند pons
Basillar a

1st
scalenus ant ms.
2nd
Lat
3rd
No brs
بس ممكن
dorso scapular a.
ماشي معاه
dorso scapular n. = n. to rhumboids

post upper 2 intercostal
suprim superior intercostal
Costo cervical Trunk
Lower 9 intercostal artries
descending aorta.
deep cervical a.

outer border of 1st rib
axillary A

innominate A = brachiocephalic Trunk

Date/ Page/

* 2 innominate veins → SVC.

* innominate a (single) → Rt comm. Carotid, → Rt sub clavian.

* aortic arch → lt comm. carotid, → lt sub clavian.

arch of aorta. → Rt innominate A. (single A.) → Rt common carotid, → Rt subclavian.

arch of aorta. → lt common carotid. → lt subclavian a.

Rt common carotid (I.J.V lat, X, M) → upper border of Thyroid cartilage. C_3-C_4

→ external carotid (outside carotid sheath)

→ internal carotid. (inside carotid sheath) [brain - circle of willis]

stylоid process (between them)

external carotid: * (branches) ; Neck of mendible = ممر. parotid G (يتقسم)

→ Maxillary A. → MMA middle meningeal A. (deep to lat ptregoid)

→ superficial Temporal. = anesthetists a.

internal carotid:

→ Post communicating + ant choroidal artries

→ MCA

→ ACA

→ ophthalmic a.

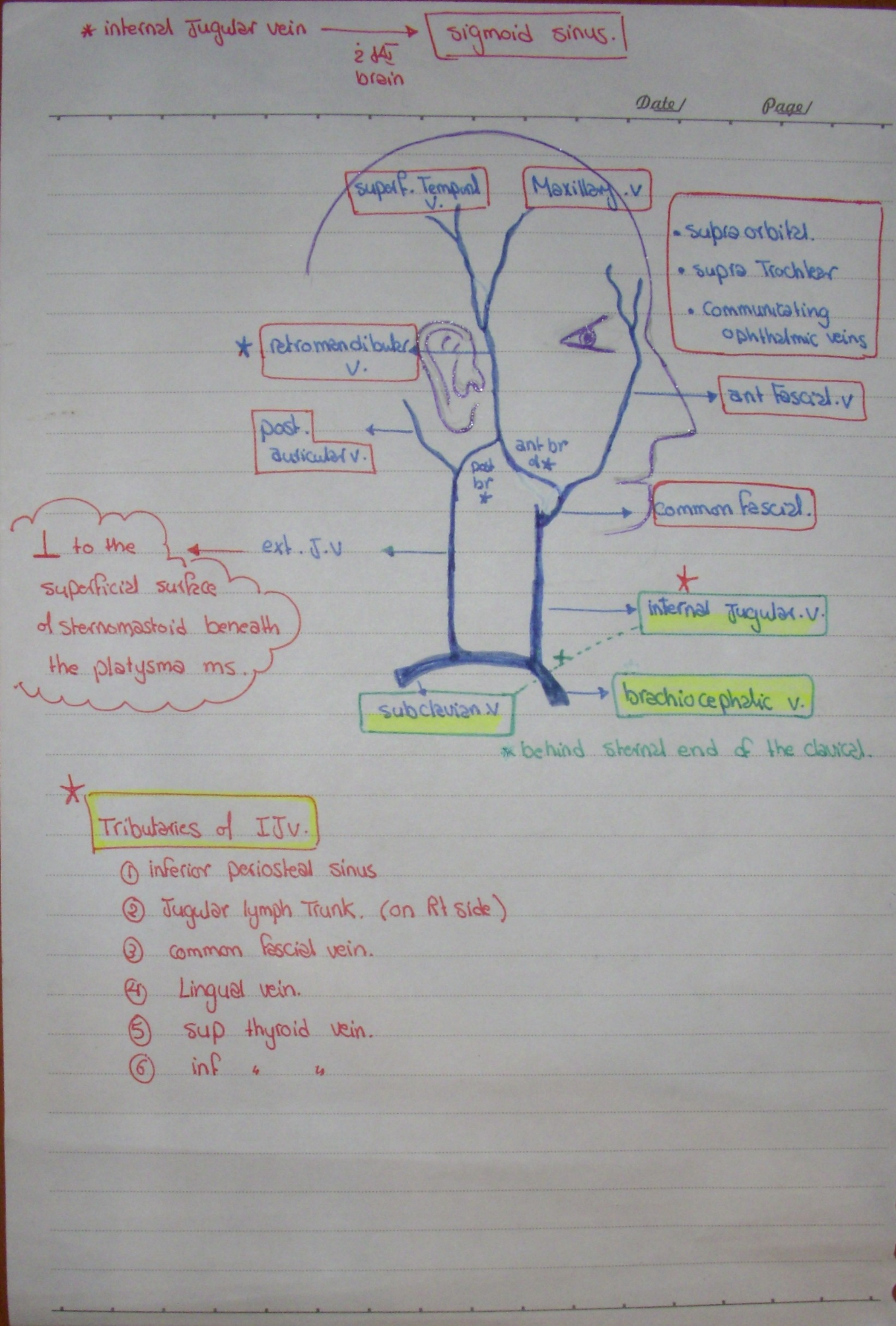
* PCA ← Basillar A.

* branches of ext carotid

Some american Ladies Found our Pyramids So Megnificent

- sup. thyroid A.
- ascending pharyngeal A.
- Lingual A → sub lingual a (ms hypoglossal وراء — tip of greater horn of hyoid bone)
- Facial A *
- occipital
- post auricular A. (upper border of post belly of digastric)
- supf. Temp
- Maxillary A.

* Facial A : deep to post belly of dig. + Stylohyoid ms & deep submand. G.


* internal Jugular vein → sigmoid sinus.
brain
Date/
Page/
superf. Tempral v.
Maxillary .v
• supra orbital.
• supra Trochlear
• Communicating ophthalmic veins
* retromendibular v.
ant fascial .v
post. auricular v.
ant br of *
post. br *
common fascial.
⊥ to the superficial surface of sternomastoid beneath the platysma ms.
ext. J.V
internal Jugular .V.
subclavian .V
brachiocephalic v.
* behind sternal end of the clavical.
Tributaries of IJv.
① inferior periosteal sinus
② Jugular lymph Trunk. (on Rt side)
③ common fascial vein.
④ Lingual vein.
⑤ sup thyroid vein.
⑥ inf " "